# How does a mother's immune system tolerate a semi-foreign fetus? - Role of Natural Killer cells in protecting the fetus, a semi-allograft with half of its genes paternally derived

Under Supervision of Dr Selma Boulenouar and Dr Francesco Colucci Ashni Khetarpal\*

#### Aim

To determine the distribution of Natural Killer cells 'in space' – location within mouse uterus, and 'in time' – location at different stages of pregnancy (virgin, early gestation and mid gestation)

#### Introduction

- Natural Killer (NK) cells constitute 70% of leukocytes in the human uterus.
- In pregnancy, a semi-allogeneic fetus is implanted into the mother's uterus. Instead of rejection by the mother's immune system, the fetus is protected by unique interactions between paternally derived MHC on the fetus and maternal NK cell receptors in the uterus. Certain MHC – NK interactions (e.g. HLA C2 – KIR A) predispose to a greater risk of pregnancy complications like pre-eclampsia, fetal growth restriction and recurrent miscarriages.
- This is because these interactions inhibit a key NK cell function: remodelling of spiral arterioles in the pregnant uterus. NK cells convert the smooth muscle wal of the arterioles into a fibrinoid epithelium, leading to vasodilation and increased blood supply to the fetus. The remodelling also decreases the pressure of blood flowing to the fetus, thereby preventing fetal damage. Incomplete spiral arteriole remodelling can lead to pre-eclampsia, fetal growth restriction and stillbirth.

Complete and Incomplete (e.g. preeclampsia) spiral arteriole remodelling

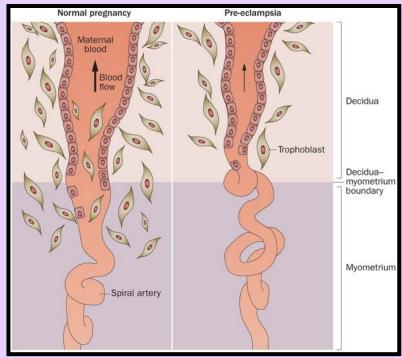

#### 7.5gd mouse: 🛾 cells stained brown

#### Methods

Implantation sites from mouse uteri were frozen into cryo-blocks and then cut and placed onto glass slides by the lab technician. I researched on Virgin, early gestation (6.5days), 7.5days and mid-gestation (9.5days) sections.

I then used immunohistochemistry to stain for NK cells. All NK cells have a receptor called NKp46, so antibodies that bind to this receptor were introduced onto the sections. The signal was further amplified using an avidin-biotin complex. A chromogen (3,3'-Diaminobenzidine) was used to visualize the stained NK cells under the microscope.

Immunohistochemistry had to be troubleshooted to get a signal specific for NK cells without background staining or tissue damage.

9.5gd mouse **NK cells** stained in brown

#### Department of Obstetrics and Gynaecology, University of Cambridge, United Kingdom

#### Results

- Below are the immunohistochemistry stains of mouse uteri sections for NKp46+ NK cells.
- Virgin mouse; NK cells stained in brown.
- Control: Virgin mouse stained with Goat Ig isotype. No NK cells seen.
- Control: 7.5gd nouse stained

with Goat Ig

isotype. No NK

cells seen.

Control: 9.5gd mouse stained with Goat Ig isotype. No NK cells seen.

- functional role in pregnancy.
- arteries as well).

My qualitative data can be combined with quantitative data from flowcytometry experiments on numbers of NK cells in different uterine compartments to understand fully how NK cells are distributed within the mouse uterus throughout pregnancy.

This will help understand the pathophysiological processes behind preeclampsia, fetal growth restriction and recurrent miscarriages. Hopefully in the future we can develop therapeutics to prevent or reverse mismatched MHC-NK cell interactions to avoid these complications altogether for the betterment of Maternal and Child Health.

- **32**:539-545.
- disorders of pregnancy. Br J Obstet Gynaecol 1991, 98:648-655.
- Gynaecol 1987, 94:649-655.
- vascular remodelling. Nat Commun 2014, 5:3359.
- Nephrology 2014, 10: 466-480.



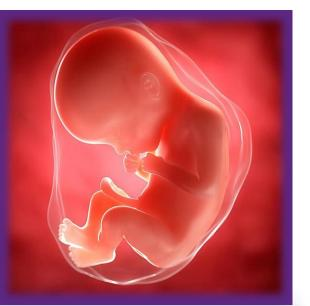

#### Conclusions

From this project, I built a timeline of the distribution of NK cells within the mouse uterus at different gestation ages (virgin, 6.5 days, 7.5 days, 9.5 days). After mid-gestation (9.5 days), NK cells do not seem to have a

We discovered the close proximity of NKp46+ NK cells to the implanting blastocyst as well as to the spiral arterioles in the mouse implantation site from early in gestation. This provides further evidence of NK cell role in interactions with trophoblast cells as well as spiral arterioles as soon as the blastocyst implants. Thus, NK cells are important in establishing as well as maintaining healthy pregnancy.

We also saw NKp46+ NK cells in the muscular wall of the uterus from as early as 6.5 gestation days, which could potentially hint us to the origin of NK cells in the uterus (although they could be entering from maternal

Previously it was thought that NK cells are absent in the virgin mouse uterus but my staining on cryosections using anti-NKp46 antibody has shown their presence in the virgin uterus as well.

## Implications of this project

### References

1. Colucci F, Boulenouar S, Kieckbusch J, Moffett A: How does variability of immune system genes affect placentation? Placenta 2011.

2. Pijnenborg R, Anthony J, Davey DA, Rees A, Tiltman A, Vercruysse L, van Assche A: Placental bed spiral arteries in the hypertensive

3. Kim YM, Bujold E, Chaiworapongsa T, Gomez R, Yoon BH, Thaler HT, Rotmensch S, Romero R: Failure of physiologic transformation of the spiral arteries in patients with preterm labor and intact membranes. Am J Obstet Gynecol 2003, 189:1063-1069. . Khong TY, Liddell HS, Robertson WB: Defective haemochorial placentation as a cause of miscarriage: a preliminary study. Br J Obstet

Hanna J, Goldman-Wohl D, Hamani Y, Avraham I, Greenfield C, Natanson-Yaron S, Prus D, Cohen-Daniel L, Arnon TI, Manaster I, et al.: Decidual NK cells regulate key developmental processes at the human fetal-maternal interface. Nat Med 2006, 12:1065-1074. Kieckbusch J, Gaynor LM, Moffett A, Colucci F: MHC-dependent inhibition of uterine NK cells impedes fetal growth and decidual

7. Chaiworapongsa T, Chaemsaithong P, Yeo L, Romero R: Pre-eclampsia: Current understanding of its pathophysiology. Nature Reviews

**MBBS** Student No: 110025630 If interested, please contact: a.a.Khetarpal@Newcastle.ac.uk



